# **RESEARCH ARTICLE**

**Open Access** 

# Qualitative assessment of EOB-GD-DTPA and Gd-BT-DO3A MR contrast studies in HCC patients and colorectal liver metastases



Vincenza Granata<sup>1</sup>, Roberta Fusco<sup>1\*</sup>, Francesca Maio<sup>2</sup>, Antonio Avallone<sup>3</sup>, Guglielmo Nasti<sup>3</sup>, Raffaele Palaia<sup>4</sup>, Vittorio Albino<sup>4</sup>, Roberto Grassi<sup>5</sup>, Francesco Izzo<sup>4</sup> and Antonella Petrillo<sup>1</sup>

# **Abstract**

**Aim:** To compare liver-specific EOB-GD-DTPA and liver-non-specific Gd-BT-DO3A MR, in hepatocellular carcinoma (HCC) and liver colorectal metastases.

**Material and methods:** Seventy HCC patients with 158 nodules and 90 colorectal liver metastases (mCRC) with 370 lesions were included in the retrospective analysis. HCC patients underwent MR at 0 time (MR0), after 3 (MR3) and 6 months (MR6) using two different CM; 69 mCRC patients underwent MR with Gd-EOB-BTPA and 21 mCRC patients with Gd-BT-DO3A. We evaluated arterial phase hyperenhancement, lesion-to-liver contrast during portal phase, hepatobiliary phase parenchymal hyperenhancement.

**Results:** In HCC patients arterial phase hyperenhancement degree was statistically higher (p = 0.03) with Gd-BT-DO3A (mean 4) than GD-EOB-DTPA (mean 2.6), while we found no significant statistical differences among mean (2.6) values at MR0 and MR6 using GD-EOB-DTPA. For all 209 patients underwent Gd-EOB-DTPA, we found that lesion-to-liver contrast during portal phase mean value was 4 while for patients underwent MR with Gd-BT-DO3A was 3 (p = 0.04). For HCC hepatobiliary phase parenchymal hyperenhancement mean value was 2.4. For mCRC patients: among 63 patients underwent previous chemotherapy hepatobiliary phase parenchymal hyperenhancement mean value was 3.1 while for 6 patients no underwent previous chemotherapy was 4 (p = 0.05).

**Conclusions:** Gd-EOB-DTPA should be chosen in pre surgical setting in patients with colorectal liver metastases.

Keywords: HCC, Colorectal liver metastases, Magnetic resonance imaging, EOB-GD-DTPA, Gd-BT-DO3A

# Introduction

Magnetic resonance imaging (MRI) is the gold standard in the detection and characterization of focal and diffuse liver diseases [1, 2], providing morphological and functional data by Diffusion Weighted imaging (DWI) and Dynamic Contrast Enhanced (DCE) sequences [3]. Contrast medium rises the detection rate of focal liver lesions by increasing the lesion-to-liver contrast. Thanks to its pharmacokinetics, as described in detail previously, "the contrast agent may be increase the characterization

of lesions by assessing changes in the perfusion, endothelial permeability, extracellular diffusion, hepatocytic uptake and biliary excretion, relating to the transfer rates between extracellular and intracellular spaces" [1]. MR contrast media (CM) are characterized into non-specific CM that distribute into the vascular and extravascular extracellular spaces, and liver-specific CM, taken up by liver cells [4]. In the clinical practice, the most used CM are gadobenate dimeglumine (Gd-BOPTA; MultiHance, Bracco Imaging, Milan, Italy), and gadolinium ethoxybenzyl diethylenetriamine pentaacetic acid (Gd-EOB-DTPA; Primovist, Bayer-Schering Pharma, Berlin, Germany) [4]. Gd-EOB-DTPA and Gd-BOPTA offer data about lesion vascularity, by analyzing their pharmacokinetics, in the

Full list of author information is available at the end of the article



<sup>\*</sup> Correspondence: r.fusco@istitutotumori.na.it

Division of Radiology, ISTITUTO NAZIONALE TUMORI – IRCCS - FONDAZIONE G. PASCALE, NAPOLI, ITALIA, Naples, Italy

different phases of contrast study, and functional data in the hepatobiliary phase performed either 20 min (Gd-EOB-DTPA) or 60–120 min (Gd-BOPTA) after injection. With Gd-EOB-DTPA, almost 50% of the injected dose is taken up by hepatocytes and excreted into the bile, while with the Gd-BOPTA only the 5% of CM is taken up by hepatocytes and excreted into the bile [1]. During the hepatobiliary phase, normal liver parenchyma is uniformly hyperintense. If there are hepatic structural changes, hepatobiliary phase is weakened or absent: primitive or secondary liver lesions are not hyperintense during this phase of contrast study since missing normal hepatocytes. So hepatobiliary phase offers data about the structure and function of liver [1-5]. Despite the proven advantages of hepatospecific contrast agents, recent studies showed that suboptimal image quality is frequently observed in the arterial phase imaging with Gd-EOB-DTPA [6-9] that could have negative effects on the characterization of hepatic

Aim of this study is to compare liver-specific EOB-GD-DTPA and liver-non-specific Gadobutrol (Gd-BT-DO3A) CM, in the detection and characterization of hepatocellular carcinoma (HCC) and liver colorectal metastases (mCRC), evaluating the advantages and limits of each one.

# **Materials and methods**

# Patient population

A retrospective study, approved by Local Ethical Committee, was performed through a computerized search of medical records on patients underwent liver MR imaging for HCC and liver metastases from May 2010 to May 2018. All data were collect with the maximal preservation of patients' privacy. For HCC populations, inclusion criteria were subjects with liver focal lesions with diameter between 1 to 2 cm with no "typical HCC" according to major and ancillary imaging features of LI-RADS [2, 3]; subjects that underwent MR study at time 0, after 3 and after 6 months according to our study protocol; all MR sequences must be considered diagnostic by expert radiologist to be included in the analysis. For mCRC patients inclusion criteria were subjects that underwent MR studies to assess the resectability or to assess perfusion parameters of the lesions; the high quality of MR images in order to assess all detected lesions.

For all patients, exclusion criteria were final imaging report did not confirm the HCC or colorectal metastases and low quality MR images.

After reviewing the medical records, we found 274 patients that met inclusion criteria, however 90 patients were excluded because the final imaging report was did not confirm the HCC or colorectal metastases and 24 because the quality of all contrast study phases was low.

The final study population included 70 HCC patients (33 women and 37 men, mean age 68 years, range, 52–83 years) with 158 nodules (tumor diameter between 1 to 2 cm) and 90 colorectal liver metastases patients (42 men and 48 women, mean age 63 years, range 38–80 years).

According to our imaging protocol, all HCC patients were subject to MR study at time 0 (MR0), after 3 (MR3) and 6 months (MR6) using two different CM. Gd-EOB-BTPA was injected at MR0 and MR6, while Gd-BT-DO3A was injected at MR3. The mean interval between pathologic examination and last MR study (MR6) was 15 days (range 4–28 days). This protocol is chose for nodules that are not classify as "typical HCC", according to major and ancillary imaging features of LI-RADS [2, 3]. No patients were subject any treatment between T0 and T6. In this study we evaluated few patients (25 out of 70, 35.7%) that we assessed in our previous study [2].

Among colorectal liver metastases patients, in 47 subjects the primary cancer was located in the rectum and in the remaining 43 subjects it was located in the colon. All patients had an adenocarcinoma and 63 patients underwent previous chemotherapy. An overall number of 370 lesions were counted in 90 patients (mean 6.4/patient, range 1–31).

Sixty-nine patients (63 patients had chemotherapy and 6 had no history of chemotherapy) underwent MR study with Gd-EOB-BTPA as a pre- surgical study to assess the resectability of the lesions, and 21 underwent MR study with Gd-BT-DO3A since we decided the use of this contrast medium for perfusion lesion assessment.

The diagnosis of metastases was retrospectively established on the basis of surgery in 42 cases, of MR follow-up in 29 cases, and by other imaging modalities (multidetector computed tomography (MDCT) and contrast-enhanced ultrasound (CEUS) in agreement) in 19 cases. The mean interval between pathologic examination and MR study was 9 days (range 4–18 days).

## MR imaging protocol

MR studies were performed using a 1.5 T MR (Magnetom Symphony, with Total Imaging Matrix Package, Siemens, Erlangen, Germany) with 8-element body and phased array coils. The MRI examination consisted of basal images taken before IV administration of contrast medium and then functional dynamic sequences obtained after IV injection of CM, acquiring the last series of images, when we used hepatospecific CM, with a delay of 20 min during the hepatobiliary excretion of the CM. The baseline sequences obtained before IV contrast medium were coronal TRUFISP T2-weighted free breathing; axial Half-Fourier Acquisition Single-Shot Turbo Spin-Echo (HASTE) T2-weighted, with controlled respiration, without and with fat-suppressed (FS)

gradient-echo pulse; coronal HASTE T2-weighted, without FS; axial flash in-out phase T1-weighted, with controlled respiration; Volumetric Interpolated Breathhold Examination (VIBE) T1-weighted SPAIR with controlled respiration; diffusion weighted imaging (DWI) with planar echo-pulse sequence (EPI) at several b value b value 0, 50, 100, 200, 400, 600, and 800 s/mm<sup>2</sup>. As liver-specific CM, the EOB-Gd-BPTA (Primovist, Bayer Schering Pharma, Germany) was employed. All patients received 0.1 ml/kg of Gd-EOB-BPTA by means of a power injector (Spectris Solaris® EP MR, MEDRAD Inc., Indianola, IA, USA), at an infusion rate of 1 ml/s. As non-specific agent the Gd-BT-DO3A (Gadovist, Bayer Schering Pharma, Germany) was employed. All patients received 0.1 ml/kg of Gd-BT-DO3A by means of a power injector (Spectris Solaris® EP MR, MEDRAD Inc., Indianola, IA, USA), at an infusion rate of 2 ml/s. After contrast medium administration, VIBE T1-weighted FS (SPAIR) sequences were acquired in different phases: hepatic arterial (35 s delay), portal venous (90 s), equilibrium or transitional (120 s) phases correlated to CM employed, and hepatobiliary excretion (20 min) phase post Gd- EOB-BPTA. Details of sequence parameters were reported in Table 1.

#### **Images analysis**

Three hepatic radiologists with more of 15 years of experience, retrospectively and independently reviewed all images. A consensus evaluation was performed when there was disagreement between the readers. The observers were blinded to clinical history and previous imaging studies.

The radiologists assessed all detected lesions in all sequences; the diagnosis of HCC nodules was based on LIRADS major features [2, 3]. A lesion was considered metastases on the basis on the MRI features [5]. The gold standard was pathologic examination on surgical specimen.

For HCC patients each observer independently evaluated the presence of arterial phase hyperenhancement using a four-point scale (1 = absent, 2 = low intensity, 3 = mild intensity, 4 = high intensity), to compare the

efficacy of the two different contrast media and to evaluate hyperenhancement.

For all patients each observer independently evaluated the lesion-to-liver contrast during portal phase of contrast study using a four-point scale (1 = absent or minimal, 2 = mild, 3 = moderate, 4 = high), to compare the efficacy of the two different contrast media in assessment of metastases, and, for HCC patients, in assessment of wash-out.

For all patients each observer independently evaluated the presence of hepatobiliary phase parenchymal hyperenhancement using a four-point scale (1 = absent, 2 = low intensity, 3 = mild intensity, 4 = high intensity), to evaluate the efficacy of EOB-GD-DTPA as a tool to assess the hepatic functionality.

Also, for all patients, each observer independently evaluated the degree of image quality degradation caused by respiratory ghost, pulsatile blood flow ghost, and susceptibility artifacts using a four-point scale (1 = absent or minimal, 2 = mild, 3 = moderate, 4 = severe) for arterial phases of studies. A "severe" score indicated that an image was uninterpretable and a "mild" score indicated that the artifacts did not affect interpretation.

#### Statistical analysis

Data were expressed in terms of mean value  $\pm$  range. Mann Whitney and Kruskal Wallis non-parametric test were performed to emphasize significant statistically difference between mean values in different population subgroups. A p value < 0.05 was considered statistically significant.

All analyses were performed using Statistics Toolbox of Matlab R2007a (The Math-Works Inc., Natick, MA).

# **Results**

In HCC patients the degree of hyperenhancement of arterial phase was statistically higher (p value = 0.032 at Mann Whitney test) with Gd-BT-DO3A (mean value 4) than GD-EOB-DTPA (mean value 2.6), while we found no significant statistical differences among mean (2.6) values at MR0 and MR6 using GD-EOB-DTPA in HCC patients (p value > 0.05 at Mann Whitney test) (Fig. 1).

**Table 1** Pulse Sequence Parameters on MR studies

Sequence	Orientation	TR/TE/FA (ms/ms/deg.)	AT (min.)	Acquisition Matrix	Slice thickness/Gap (mm)	Fat Suppression
TRUFISP T2-W	Coronal	4.30/2.15/80	0.46	512×512	4/0	without
HASTE T2-W	Axial	1500/90/170	0.36	320 × 320	5 / 0	Without and with (SPAIR)
HASTE T2w	Coronal	1500/92/170	0.38	$320 \times 320$	5 / 0	without
In-Out phase T1-W	Axial	160/2.35/70	0.33	256 × 192	5 / 0	without
DWI	Axial	7500/91/90	7	192 × 192	3 / 0	without
VIBE T1-W	Axial	4.80/1.76/12	0.18	$320 \times 260$	3 / 0	with (SPAIR)

Note. W Weighted, TR Repetition time, TE Echo time, FA Flip angle, AT Acquisition time, SPAIR Spectral Adiabatic Inversion Recovery, HASTE Half-Fourier acquisition single-shot turbo spin-echo, DWI Diffusion-weighted imaging VIBE Volumetric interpolated breath hold examination

Granata et al. Infectious Agents and Cancer

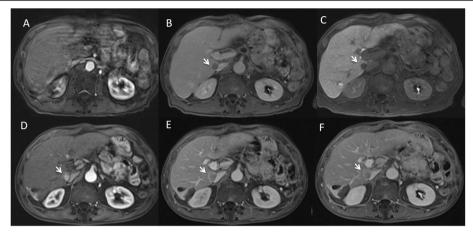

**Fig. 1** Man 73 years with HCC nodule. In **a, b** and **c** GD-EOB-DTPA M0 study. In **a** arterial phase (VIBE T1-W FS), the HCC located to VII segment is not detect and it is due to lower quality of this phase. In **b** (late phase of contrast study) and **c** (HPB phase of contrast study) the nodule is detected (arrows). In D, E and F Gd-BT-DO3A M3 study. In **d** (arterial phase) the HCC nodule (arrow) shows wash-in with wash-out and capsule appearance during portal (**e**) and equilibrium (**f**) phase of contrast study

For all 209 patients that underwent Gd-EOB-DTPA, we found that the mean value of the lesion-to-liver contrast during portal phase was 4, while for the patients (n = 91) that underwent MR study with Gd-BT-DO3A, the lesion-to-liver contrast during portal phase was 3 (range 2–4; the results were statistically significant, p value = 0.041 at Mann Whitney test), with lower values in patients that underwent chemotherapy (Fig. 2).

For HCC patients (140 studies evaluated) the mean value of hepatobiliary phase parenchymal hyperenhancement was 2.4 (range 2–4).

For colorectal patients (69 studies evaluated): among 63 patients that underwent previous chemotherapy the mean value of hepatobiliary phase parenchymal hyperenhancement was 3.1 (range 2–4) while for the 6 patients that had no previous chemotherapy the value of hepatobiliary phase parenchymal hyperenhancement according to the score was 4 (the results were statistically significant, p value = 0.045 at Mann Whitney test).

We evaluated 300 arterial phases to assess the image quality degradation. The mean score for all arterial phase with Gd-BT-DO3A (91 studies) was 1, while the mean score for all arterial phase with GD-EOB-DTPA (209 studies) was 3 (range 1–4) (the results were statistically significant, p value = 0.039 at Mann Whitney test). In 52 (24.9%) cases the images, during arterial phase with GD-EOB-DTPA, were unfit for diagnosis. Our results are summarized in Tables 2 and 3.

#### Discussion

At the best of our knowledge this study is the first that compare EOB-GD-DTPA and Gd-BT-DO3A CM in the assessment of HCC and colorectal metastases, evaluating the degree of hyperenhancement of arterial phase and

the image quality degradation during this phase of contrast study, the lesion-to-liver contrast during portal phase and the hepatobiliary phase parenchymal hyperenhancement. Although some HCC patients of this study have just evaluated in an our previous study [2], in which we assessed the degree of hyperenhancement and the image quality degradation during arterial phase. Now we evaluated a larger sample size compared to our previous study [2], assessed also mCRC patients and others functional parameters as the lesion-to-liver contrast during portal phase and the hepatobiliary phase parenchymal hyperenhancement. These features are all parameters that a radiologist should assess during the characterization, so that we think that it is important know the advantages and the limits of different contrast agents in order to choose the more appropriate according to the clinical question. Tumour characterization is a complex analysis based on the evaluation of the morphological and functional features of the lesion on the various sequences during MR study. Dynamic contrast enhanced MR imaging during the different phases of contrast study has an important role in this process by showing differences of CM spreading between the vascular and extravascular spaces of tumors and liver parenchyma [6]. GD-EOB-DTPA provides similar data compared to non-specific gadolinium during the arterial and portal phases, but enhancement in the equilibrium phase has contribution from hepatic cellular uptake in addition to contrast in the intravascular and extracellular spaces. So, this phase is better called as "late dynamic phase" [6]. However, recent studies showed that suboptimal image quality is frequently observed in the arterial phase imaging with Gd-EOB-DTPA [7-9]. The phenomenon was named "severe respiratory motion

Granata et al. Infectious Agents and Cancer

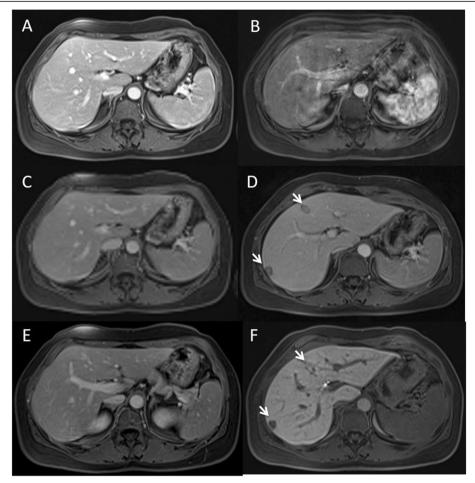

**Fig. 2** Woman 42 years with colon cancer. Gd-BT-DO3A (**a, c** and **e**) and GD-EOB-DTPA (**b, d** and **f**) studies performed 15 days away. During Gd-BT-DO3A (**a, c** and **e**) contrast study the metastases are nor detected while after GD-EOB-DTPA (**b, d** and **f**) contrast agent the metastases are detected (arrow)

**Table 2** Results, in terms of mean value, obtained with Gd-BT-DO3A

Description	Score (Mean Value)
Reader 1	Gd-BT-DO3A
Degree of hyperenhancement of arterial phase	4
Lesion-to-liver contrast during portal phase	3
Quality of arterial phases	1
Reader 2	
Degree of hyperenhancement of arterial phase	4
Lesion-to-liver contrast during portal phase	3
Quality of arterial phases	1
Reader 3	
Degree of hyperenhancement of arterial phase	4
Lesion-to-liver contrast during portal phase	2.9
Quality of arterial phases	1

artifact", and the cause of this is unknown and was first described as acute self-limiting dyspnea [8]. Akai et al. evaluated rapid respiratory effect of Gd-EOB-DTPA in an experimental study on mice [10]. As described in detail previously by [10], "the respiratory effect of gadoteridol and gadopentetate dimeglumine to compare with gadoxetate disodium showed that gadoxetate disodium increased the respiratory rate rapidly, and the effect on respiration tended to be larger than gadoteridol and gadopentetate dimeglumine". Also Davenport et al. evaluated whether acute transient dyspnea and/or arterial phase image degradation occurs more or less often after injection of Gd-EOB-DTPA compared to gadobenate dimeglumine. They showed that more patient complaints of acute transient dyspnea occurred after gadoxetate disodium administration than gadobenate dimeglumine (14% [14 of 99] vs 5% [5 of 99]). There were significantly more severely degraded arterial phase data sets for gadoxetate disodium than for gadobenate dimeglumine [11]. In our study the image quality

Table 3 Results, in terms of mean value, obtained with GD-EOB-DTPA

Description	Score (Mean Value)		
Reader 1	GD-EOB-DTPA		
Degree of hyperenhancement of arterial phase	2.7		
Lesion-to-liver contrast during portal phase	4		
Hepatobiliary phase parenchymal hyperenhancement	2,4 for HCC; 2,9 for mCRC with previous chemotherapy; 4 for mCRC without previous chemotherapy		
Quality of arterial phases	2.9		
Reader 2			
Degree of hyperenhancement of arterial phase	2.5		
Lesion-to-liver contrast during portal phase	4		
Hepatobiliary phase parenchymal hyperenhancement	2,5 for HCC; 3 for mCRC with previous chemotherapy; 4 for mCRC without previous chemotherapy		
Quality of arterial phases	3		
Reader 3			
Degree of hyperenhancement of arterial phase	2.6		
Lesion-to-liver contrast during portal phase	4		
Hepatobiliary phase parenchymal hyperenhancement	2,4 for HCC; 3,3 for mCRC with previous chemotherapy; 4 for mCRC without previous chemotherapy		
Quality of arterial phases	3		

degradation was lower with Gd-BT-DO3A (mean score was 1) than with GD-EOB-DTPA (mean score was 3). There was significant statistically difference between the quality on arterial phase with Gd-BT-DO3A and the quality on arterial phase with GD-EOB-DTPA and in 25 cases the images, during arterial phase with GD-EOB-DTPA, were uninterpretable. According to previous reports, the incidence of "transient severe motion" in the arterial phase during Gd-EOB-DTPA studies ranges from 4.8 to 18.3% [9, 12–14]. Dyspnea, whether induced by gadoxetic acid or as the result of breathlessness due to long breath-hold time, may disturb breath-holding and degrade arterial phase image quality. Therefore, according to several studies, reducing breath-hold time, during this phase may be crucial in reducing dyspnea and motion artifacts resulting in improved image quality [15]. Yoo et al. assessed whether a short breath-hold technique can improve arterial phase image quality in Gd-EOB-DTPA MRI compared with a conventional long breath-hold technique and also to objectively evaluate if shortening breath-hold time can reduce gadoxetic acidrelated respiratory difficulty by evaluating respiratoryrelated graphs [15]. They concluded that the short breath-hold MR technique, CAIPIRINHA, showed better image quality with less degraded arterial phase and a lower incidence of breath- hold difficulty and gadoxetic acid-related dyspnea than the conventional long breathhold technique [15].

When we analyzed the degree of hyperenhancement of arterial phase, we found that the degree was higher with Gd-BT-DO3A than GD-EOB-DTPA, with significant

statistically difference (p value = 0.02 at Kruskal Wallis test). In dynamic vascular imaging, the total amount of gadolinium administered is of crucial importance as the enhancement during the first-pass is directly related to the intrinsic relaxivity of the CM and its dosage, as long as there are no saturation effects. In dynamic vascular imaging, Gd-BT-DO3A may have the advantage of a higher gadolinium dose [16]. Also MRI with liver-specific contrast medium showed less intense vascular and parenchymal enhancement compared to not specific contrast medium with an early parenchymal enhancement after Gd-EOB-DTPA [16]. So, according to our results we think that the choice of CM should evaluate the rule of arterial phase during the step of characterization of a lesion. In fact, in HCC patients, it is known that the hyperenhancement during arterial phase is a major feature according to LIRADS [2, 3], although this parameter has a lower sensitivity, specificity, positive predictive value, negative predictive value and diagnostic accuracy than hypointensity on hepatospecific phase [2, 3]. However, when we evaluate a cirrhotic patient, we assessing all hepatic parenchyma in which we can found nodules in different phase of evolution or treated nodules. Considering that the ablated area are evaluated according to modified response evaluation criteria in solid tumors (mRECIST) [17], in HCC patient we should obtain the best quality of the arterial phase. So, in this setting we suggest to evaluate the HCC patients alternating these contrast media [2, 3].

In the assessment of lesion-to-liver contrast during portal phase, we showed that in all 209 patients that underwent Gd-EOB-DTPA, the mean value was 4, while for the patients (n = 91) that underwent MR study with Gd-BT-DO3A, the lesion-to-liver contrast during portal phase was 3 (range 2-4), with lower values in patients that underwent chemotherapy. The change in signal of liver parenchyma is the basis for an increased liver-lesion contrast and for an increase in detection, characterization and localization [18]. The arterial and portal phase during dynamic studies after Gd-EOB-DTPA were initially assumed to be comparable to arterial and portal phase after extracellular contrast agents [19-21]. However, recent studies showed that MRI with liver-specific contrast agents showed less intense vascular and parenchymal enhancement compared to gadobutrol [22, 23]. Schalkx et al. showed that parenchymal enhancement due to hepatocytic uptake of gadoxetate can start as early as in the late arterial phase [23] similar to the results of Reimer et al. [24], Dahlqvist Leinhard et al. [25], Frydrychowicz et al. [26] and Feuerlein et al. [20] suggesting that hepatocytes uptake may start earlier than late phase. Filippone et al. compared two hepatospecific contrast media and showed that in arterial phase, the S/N ratio was comparable for gadoxetic acid and gadobenate dimeglumine, while in the portal-venous and equilibrium phases, the S/N ratio for gadobenate dimeglumine was less than for gadoxetic acid due to an early accumulation phase [27]. In our opinion this earlier uptake during portal phase causes a higher lesion-to-liver contrast in the gadoxetic acid group compared to gadobutrol group and this is more evident in patients that underwent previous chemotherapy [28]. In fact liver steatosis, post chemotherapy, by decreasing the difference in contrast between hepatic parenchyma and lesions, may reduce diagnostic performance of Gd-BT-DO3A MR studies compared to Gd-EOB-DTPA MR studies. So we suggest that in all patients with liver metastases that underwent chemotherapy in pre surgical setting needs to be evaluated with Gd-EOB-DTPA contrast agent to detect and localize all lesions.

Based on our results, to evaluate the efficacy of GD-EOB- DTPA as a tool to assess the hepatic functionality, for HCC patients (140 studies) the mean value of hepatobiliary phase parenchymal hyperenhancement was 2.4 (range 2–4). For colorectal patients: amoung 63 patients that underwent previous chemotherapy the mean value of hepatobiliary phase parenchymal hyperenhancement was 3.1 (range 2-4) while for the 6 patients that had no previous chemotherapy the mean value of hepatobiliary phase parenchymal hyperenhancement was 4. DCE-MRI with hepatospecific contrast agents has been proposed for the assessment of liver function and staging of liver fibrosis [29, 30]. The possibility to assess regional contrast agent uptake may be useful for preoperative quantification of liver function in patients undergoing hepatic surgery. Several studies performed in patients with chronic liver disease have evaluated the relationships between Gd-EOB-DTPA enhancement of the liver parenchyma and the Child-Pugh classification, indocyanine green retention rate clearance, and liver fibrosis [31–38]. MRI-based indices using the signal intensity measured 20 min after Gd-EOB-DTPA injection, relative enhancement of the liver, increase rate of the liver-to-muscle ratio, liver-to-muscle ratio and liver-to-spleen ratio have all been proposed for the evaluation of liver function [31–39]. However, MRI signal intensity is not an absolute value and it may depend on different parameters so that the quantitative comparison of signal intensity between the images before and after contrast enhancement may not be correlated in a straightforward manner.

Some limitations of our study must be considered. First, since this was a retrospective study, there may have been potential selection bias. Second the assessment is made by a qualitative method and the results are served in consensus so we did not evaluate the inter-reader agreement. Third, different radiological units performed Gd-EOB-DTPA MR studies and Gd-BT-DO3A MR studies; however, we made our best effort to use appropriate images with good quality to evaluate all lesions. Fourth, some patients had a pathologic diagnosis of HCCs or metastases based only on biopsy findings; however, the majority of our study patients had undergone surgical resection.

Another limits of this study in related to the non-evaluation of the role of DWI in the HCC and metastasis assessment [39–42]. DWI has been applied to liver imaging as an excellent tool for detection and characterization of focal liver lesions. The assessment of DW images can be done qualitatively and quantitatively, through the apparent diffusion coefficient (ADC) map. The role of DWI and functional parameters extracted by DWI in HCC and liver metastases patient has been evaluated by different studies, showed that the DWI could be used as a helpful diagnostic tool [43–47].

# **Conclusion**

Dynamic contrast enhanced MR imaging during the different phases of contrast study has an important role in tumor detection, characterization and localization. Despite the advantages due to use of hepato-specific contrast agents these contrast agents has less intense vascular and parenchymal enhancement compared to not specific contrast agents and parenchymal enhancement due to hepatocytic uptake of gadoxetate acid should start as early as in the late arterial phase. Also, the "transient severe motion" in the arterial phase during Gd-EOB-DTPA MR studies, that should degrade arterial phase image quality so as the degree of hyperenhancement of arterial phase higher with Gd-BT-DO3A than GD-EOB-DTPA, may be considered during HCC studies. Conversely, Gd-EOB-DTPA should be chosen in pre surgical setting in patients with colorectal liver metastases.

#### Acknowledgements

The authors are grateful to Alessandra Trocino, librarian at the National Cancer Institute of Naples, Italy. Additionally, authors are grateful to Rita Guarino and Assunta Zazzaro for their collaboration.

#### Authors' contributions

Each author has participated sufficiently to take public responsibility for the manuscript content. All authors read and approved the final manuscript.

#### **Funding**

No funding

#### Availability of data and materials

All data are included in the manuscript.

#### Ethics approval and consent to participate

The research involves human participants. This retrospective study was approved by Local Ethical Committee.

All procedures performed in studies involving human participants were in accordance with the ethical standards of the institutional and/or national research committee and with the 1964 Helsinki declaration and its later amendments or comparable ethical standards.

Informed consent was obtained from all individual participants included in the study.

#### Consent for publication

Each author gives consent for publication.

#### Competing interests

The authors declare that they have no competing interests.

#### Author details

<sup>1</sup>Division of Radiology, ISTITUTO NAZIONALE TUMORI – IRCCS - FONDAZIONE G. PASCALE, NAPOLI, ITALIA, Naples, Italy. <sup>2</sup>Division of Radiology, Università degli Studi di Napoli Federico II, Naples, Italy. <sup>3</sup>Division of Abdominal Oncology, ISTITUTO NAZIONALE TUMORI – IRCCS - FONDAZIONE G. PASCALE, NAPOLI, ITALIA, Naples, Italy. <sup>4</sup>Division of Abdominal Surgical Oncology, Hepatobiliary, ISTITUTO NAZIONALE TUMORI – IRCCS - FONDAZIONE G. PASCALE, NAPOLI, ITALIA, Naples, Italy. <sup>5</sup>Division of Radiology, Università degli Studi della Campania Luigi Vanvitelli, Naples, Italy.

# Received: 25 February 2019 Accepted: 20 November 2019 Published online: 27 November 2019

#### References

- Van Beers BE, Pastor CM, Hussain HK. Primovist, Eovist: what to expect? J Hepatol. 2012;57(2):421–9.
- Granata V, Fusco R, Avallone A, Filice F, Tatangelo F, Piccirillo M, Grassi R, Izzo F, Petrillo A. Critical analysis of the major and ancillary imaging features of LI-RADS on 127 proven HCCs evaluated with functional and morphological MRI: lights and shadows. Oncotarget. 2017;8(31):51224–37.
- Granata V, Fusco R, Avallone A, Catalano O, Filice F, Leongito M, Palaia R, Izzo F, Petrillo A. Major and ancillary magnetic resonance features of LI-RADS to assess HCC: an overview and update. Infect Agent Cancer. 2017;12:23.
- Granata V, Cascella M, Fusco R, dell'Aprovitola N, Catalano O, Filice S, Schiavone V, Izzo F, Cuomo A, Petrillo A. Immediate Adverse Reactions to Gadolinium-Based MR Contrast Media: A Retrospective Analysis on 10,608 Examinations. Biomed Res Int. 2016;2016:3918292.
- Granata V, Catalano O, Fusco R, Tatangelo F, Rega D, Nasti G, Avallone A, Piccirillo M, Izzo F, Petrillo A. The target sign in colorectal liver metastases: an atypical Gd-EOB-DTPA "uptake" on the hepatobiliary phase of MR imaging. Abdom Imaging. 2015;40(7):2364–71.
- Goodwin MD, Dobson JE, Sirlin CB, Lim BG, Stella DL. Diagnostic challenges and pitfalls in MR imaging with hepatocyte-specific contrast agents. Radiographics. 2011;31:1547–68.
- Davenport MS, Viglianti BL, Al-Hawary MM, Caoili EM, Kaza RK, Liu PS, Maturen KE, Chenevert TL, Hussain HK. Comparison of acute transient dyspnea after intravenous adminis- tration of gadoxetate disodium and gadobenate dimeglumine: effect on arterial phase image quality. Radiology. 2013;266:452–61.

- Pietryga JA, Burke LM, Marin D, Jaffe TA, Bashir MR. Respiratory motion artifact affecting hepatic arterial phase imaging with gadoxetate disodium: examination recovery with a multiple arterial phase acquisition. Radiology. 2014;271:426–34.
- Davenport MS, Bashir MR, Pietryga JA, Weber JT, Khalatbari S, Hussain HK.
   Dose-toxicity relationship of gadoxetate disodium and transient severe respiratory motion artifact. AJR Am J Roentgenol. 2014;203:796–802.
- Akai H, Yasaka K, Nojima M, Kunimatsu A, Inoue Y, Abe O, Ohtomo K, Kiryu S. Gadoxetate disodium-induced tachypnoea and the effect of dilution method: a proof-of-concept study in mice. Eur Radiol. 2017 Sep;11.
- Davenport MS, Viglianti BL, Al-Hawary MM, Caoili EM, Kaza RK, Liu PS, Maturen KE, Chenevert TL, Hussain HK. Comparison of acute transient dyspnea after intravenous administration of gadoxetate disodium and gadobenate dimeglumine: effect on arterial phase image quality. Radiology. 2013;266(2):452–61.
- Bashir MR, Castelli P, Davenport MS, Larson D, Marin D, Hussain HK, Jaffe TA. Respiratory motion artifact affecting hepatic arterial phase MR imaging with gadoxetate disodium is more common in patients with a prior episode of arterial phase motion associated with gadoxetate disodium. Radiology. 2015;274:141–8.
- 13. Pietryga JA, Burke LM, Marin D, Jaffe TA, Bashir MR. Respiratory motion artifact affect- ing hepatic arterial phase imaging with gadoxetate disodium: examination recovery with a multiple arterial phase acquisition. Radiology. 2014;271:426–34.
- Davenport MS, Caoili EM, Kaza RK, Hussain HK. Matched within-patient cohort study of transient arterial phase respiratory motion-related artifact in MR imaging of the liver: gadoxetate disodium versus gadobenate dimeglumine. Radiology. 2014;272:123–31.
- 15. Yoo JL, Lee CH, Park YS, Kim JW, Lee J, Kim KA, Seol HY, Park CM. The short breath-hold technique, controlled aliasing in parallel imaging results in higher acceleration, can be the first step to overcoming a degraded hepatic arterial phase in liver magnetic resonance imaging: a prospective randomized control study. Investig Radiol. 2016;51(7):440–6.
- Schalkx HJ, van Stralen M, Coenegrachts K, van den Bosch MA, van Kessel CS, van Hillegersberg R, van Erpecum KJ, Verkooijen HM, Pluim JP, Veldhuis WB, van Leeuwen MS. Liver perfusion in dynamic contrast-enhanced magnetic resonance imaging (DCE-MRI): comparison of enhancement in Gd-BT-DO3A and Gd-EOB DTPA in normal liver parenchyma. Eur Radiol. 2014;24(9):2146–56
- Lencioni R, Llovet JM. Modified RECIST (mRECIST) assessment for hepatocellular carcinoma. Semin Liver Dis. 2010;30(1):52–60.
- Saito K, Kotake F, Ito N, et al. Gd-EOB-DTPA enhanced MRI for hepatocellular carcinoma: quantitative evaluation of tumor enhancement in hepatobiliary phase. Magn Reson Med Sci. 2005;4:1–9.
- Vogl TJ, Kummel S, Hammerstingl R, et al. Liver tumors: comparison of MR imaging with Gd-EOB-DTPA and Gd-DTPA. Radiology. 1996;200:59–67.
- 20. Feuerlein S, Gupta RT, Boll DT, Merkle EM. Hepatocellular MR contrast agents: enhancement characteristics of liver parenchyma and portal vein after administration of gadoxetic acid in comparison to gadobenate dimeglumine. Eur J Radiol. 2012;81(9):2037–41.
- Cruite I, Schroeder M, Merkle EM, Sirlin CB. Gadoxetate disodium-enhanced MRI of the liver: part 2, protocol optimization and lesion appearance in the cirrhotic liver. AJR Am J Roentgenol. 2010;195(1):29–41.
- Campos JT, Sirlin CB, Choi JY. Focal hepatic lesions in Gd- EOB-DTPA enhanced MRI: the atlas. Insights Imaging. 2012;3(5):451–74.
- Schalkx HJ, van Stralen M, Coenegrachts K, van den Bosch MA, van Kessel CS, van Hillegersberg R, van Erpecum KJ, Verkooijen HM, Pluim JP, Veldhuis WB, van Leeuwen MS. Liver perfusion in dynamic contrast-enhanced magnetic resonance imaging (DCE-MRI): comparison of enhancement in Gd-BT-DO3A and Gd-EOB-DTPA in normal liver parenchyma. Eur Radiol. 2014 Sep;24(9):2146–56.
- Reimer P, Rummeny EJ, Daldrup HE, Hesse T, Balzer T, Tombach B, Peters PE. Enhancement characteristics of liver metastases, hepato- cellular carcinomas, and hemangiomas with Gd-EOB-DTPA: prelim- inary results with dynamic MR imaging. Eur Radiol. 1997;7(2):275–80.
- Dahlqvist Leinhard O, Dahlstrom N, Kihlberg J, Sandström P, Brismar TB, Smedby O, Lundberg P. Quantifying differences in hepatic uptake of the liver specific contrast agents Gd-EOB-DTPA and Gd-BOPTA: a pilot study. Eur Radiol. 2012;22(3):642–53.
- 26. Frydrychowicz A, Nagle SK, D'Souza SL, Vigen KK, Reeder SB. Optimized high-resolution contrast-enhanced hepatobiliary imaging at 3 tesla: a cross-

- over comparison of gadobenate dimeglumine and gadoxetic acid. J Magn Reson Imaging. 2011;34(3):585–94.
- Filippone A, Blakeborough A, Breuer J, Grazioli L, Gschwend S, Hammerstingl R, Heinz-Peer G, Kittner T, Laghi A, Leen E, Lencioni R, Lucidarme O, Remplik P, Robinson PJ, Ruehm SG, Schaefer F, Stoupis C, Tombach B, Valette PJ, Zech CJ, Huppertz A. Enhancement of liver parenchyma after injection of hepatocyte-specific MRI contrast media: a comparison of gadoxetic acid and gadobenate dimeglumine. J Magn Reson Imaging, 2010;31(2):356–64.
- Granata V, Fusco R, Avallone A, Catalano O, Piccirillo M, Palaia R, Nasti G, Petrillo A, Izzo F. A radiologist's point of view in the presurgical and intraoperative setting of colorectal liver metastases. Future Oncol. 2018. https://doi.org/10.2217/fon-2018-0080.
- Tsuda N, Okada M, Murakami T. New proposal for the staging of nonalcoholic steatohepatitis: evaluation of liver fibrosis on Gd-EOB-DTPAenhanced MRI. Eur J Radiol. 2010;73:137–42.
- Planchamp C, Pastor CM, Balant L, Becker CD, Terrier F, Gex-Fabry M. Quantification of Gd-BOPTA uptake and biliary excretion from dynamic magnetic resonance imaging in rat livers: model validation with 153Gd-BOPTA. Investig Radiol. 2005;40:705–14.
- Tajima T, Takao H, Akai H, Imamura H, Watanabe Y, Shibahara J, Kokudo N, Akahane M, Ohtomo K. Relationship between liver function and liver signal intensity in hepatobiliary phase of gadolinium ethoxybenzyl diethylenetriamine pentaacetic acid-enhanced magnetic resonance imaging. J Comput Assist Tomogr. 2010;34:362–6.
- Motosugi U, Ichikawa T, Sou H, Sano K, Tominaga L, Kitamura T, Araki T. Liver parenchymal enhancement of hepatocyte-phase images in Gd-EO B-DTPA-enhanced MR imaging: which biological markers of the liver function affect the enhancement? J Magn Reson Imaging. 2009;30:1042–6.
- Tamada T, Ito K, Higaki A, Yoshida K, Kanki A, Sato T, Higashi H, Sone T. Gd-EOB-DTPA-enhanced MR imaging: evaluation of hepatic enhancement effects in normal and cirrhotic livers. Eur J Radiol. 2011;80:311–6.
- Motosugi U, Ichikawa T, Oguri M, Sano K, Sou H, Muhi A, Matsuda M, Fujii H, Enomoto N, Araki T. Staging liver fibrosis by using liver-enhancement ratio of gadoxetic acid-enhanced MR imaging: comparison with aspartate aminotransferase-to-platelet ratio index. Magn Reson Imaging. 2011;29: 1047–52
- Utsunomiya T, Shimada M, Hanaoka J, Kanamoto M, Ikemoto T, Morine Y, Imura S, Harada M. Possible utility of MRI using Gd-EOB-DTPA for estimating liver functional reserve. J Gastroenterol. 2012;47:470–6.
- Nishie A, Ushijima Y, Tajima T, Asayama Y, Ishigami K, Kakihara D, Nakayama T, Takayama Y, Okamoto D, Abe K, Obara M, Yoshimitsu K, Honda H. Quantitative analysis of liver function using superparamagnetic iron oxideand Gd-EOB-DTPA-enhanced MRI: comparison with technetium-99m galactosyl serum albumin scintigraphy. Eur J Radiol. 2012;81:1100–4.
- Watanabe H, Kanematsu M, Goshima S, Kondo H, Onozuka M, Moriyama N, Bae KT. Staging hepatic fibrosis: comparison of gadoxetate disodiumenhanced and diffusion-weighted MR imaging-preliminary observations. Radiology. 2011;259:142–50.
- Katsube T, Okada M, Kumano S, Imaoka I, Kagawa Y, Hori M, Ishii K, Tanigawa N, Imai Y, Kudo M, Murakami T. Estimation of liver function using T1 mapping on Gd-EOB-DTPA-enhanced magnetic resonance imaging. Investig Badiol. 2011;46:277–83.
- Galia M, Agnello F, Sparacia G, Matranga D, Albano D, Midiri M, Lagalla R. Evolution of indeterminate hepatocellular nodules at Gd-EOB-DPTAenhanced MRI in cirrhotic patients. Radiol Med. 2018 Jul;123(7):489–97.
- Granata V, Fusco R, Filice S, Incollingo P, Belli A, Izzo F, Petrillo A. Comment on "State of the art in magnetic resonance imaging of hepatocellular carcinoma": the role of DWI. Radiol Oncol. 2019 Jul 13.
- Calistri L, Castellani A, Matteuzzi B et al. Focal Liver Lesions Classifications and Characterization. What Value do DWI and ADC have? J Comput Assist Tomogr 40:701–8.
- Izzo F, Granata V, Grassi R, Fusco R, Palaia R, Delrio P, Carrafiello G, Azoulay D, Petrillo A, Curley SA. Radiofrequency Ablation and Microwave Ablation in Liver Tumors: An Update. Oncologist. 2019 Jun 19. pii:theoncologist.2018–0337.
- Granata V, Fusco R, Setola SV, Picone C, Vallone P, Belli A, Incollingo P, Albino V, Tatangelo F, Izzo F, Petrillo A. Microvascular invasion and grading in hepatocellular carcinoma: correlation with major and ancillary features according to LIRADS. Abdom Radiol (NY). 2019;44(8):2788–800.
- 44. Granata V, Fusco R, Filice S, Catalano O, Piccirillo M, Palaia R, Izzo F, Petrillo A. The current role and future prospectives of functional parameters by

- diffusion weighted imaging in the assessment of histologic grade of HCC. Infect Agent Cancer. 2018;13:23.
- Granata V, Md FR, Catalano O, Filice S, Avallone A, Piccirillo M, Leongito M, Palaia R, Grassi R, Izzo F, Petrillo A. Uncommon neoplasms of the biliary tract: radiological findings. Br J Radiol. 2017;90(1078):20160561.
- Granata V, Fusco R, Catalano O, Avallone A, Palaia R, Botti G, Tatangelo F, Granata F, Cascella M, Izzo F, Petrillo A. Diagnostic accuracy of magnetic resonance, computed tomography and contrast enhanced ultrasound in radiological multimodality assessment of peribiliary liver metastases. PLoS One. 2017;12(6):e0179951.
- Granata V, Fusco R, Catalano O, Avallone A, Leongito M, Izzo F, Petrillo A. Peribiliary liver metastases MR findings. Med Oncol. 2017;34(7):124.

# **Publisher's Note**

Springer Nature remains neutral with regard to jurisdictional claims in published maps and institutional affiliations.

## Ready to submit your research? Choose BMC and benefit from:

- fast, convenient online submission
- thorough peer review by experienced researchers in your field
- rapid publication on acceptance
- support for research data, including large and complex data types
- gold Open Access which fosters wider collaboration and increased citations
- maximum visibility for your research: over 100M website views per year

# At BMC, research is always in progress.

Learn more biomedcentral.com/submissions

